RESEARCH



Treatment of ureteropelvic junction obstruction in patients with renal calculi via laparoscopic pyeloplasty and flexible vacuumassisted ureteral access sheath ureteroscopy: a multicenter retrospective observational study

Yang Mi^{1†}, Zhiqin Kang^{2†}, Jingyu Wang^{1†}, Liang Yan¹ and Jun Zhang^{3*}

Abstract

Background Ureteropelvic junction obstruction (UPJO) is a common obstructive disease of the urinary tract. UPJO patients commonly exhibit coexistent renal calculi. The main aim of therapy is to relieve the obstruction and remove the stones at the same time.

Methods This retrospective study included 110 patients diagnosed with UPJO coexisting with multiple renal calculi at Shanxi Bethune Hospital and the First Hospital of Shanxi Medical University between March 2016 and January 2022. Patients were divided according to the methods used for dealing with UPJO and renal calculi. In Group A, patients underwent traditional open pyeloplasty and pyelolithotomy. In Group B, patients underwent percutaneous nephrolithotomy first and then laparoscopic pyeloplasty. In Group C, patients underwent flexible cystoscopy to remove stones and then laparoscopic pyeloplasty. In Group D, patients underwent flexible vacuum-assisted ureteral access sheath (FV-UAS)assisted flexible ureteroscopy (f-URS) and underwent laparoscopic pyeloplasty. The stones were broken up using a holmium laser. The pyeloplasty success rate, stone clearance rate, operation time, bleeding amount, complication occurrence rate, postsurgical pain, length of stay, and hospitalization cost were compared between the groups. The follow-up period was at least 2 years.

Results The use of f-URS and the FV-UAS, significantly increased the renal stone clearance rate and significantly reduced the complication incidence and operation time in UPJO patients with multiple coexisting renal calculi.

¹Yang Mi, Zhiqin Kang and Jingyu Wang contributed equally to this work.

*Correspondence: Jun Zhang zhangjun617614@163.com

Full list of author information is available at the end of the article



© The Author(s) 2024. **Open Access** This article is licensed under a Creative Commons Attribution 4.0 International License, which permits use, sharing, adaptation, distribution and reproduction in any medium or format, as long as you give appropriate credit to the original author(s) and the source, provide a link to the Creative Commons licence, and indicate if changes were made. The images or other third party material in this article are included in the article's Creative Commons licence, unless indicated otherwise in a credit line to the material. If material is not included in the article's Creative Commons licence, unless indicated otherwise in a credit line to the material. If material is not included in the article's Creative Commons licence and your intended use is not permitted by statutory regulation or exceeds the permitted use, you will need to obtain permission directly from the copyright holder. To view a copy of this licence, visit http://creativecommons.org/licenses/by/40./ The Creative Commons Public Domain Dedication waiver (http://creativecommons.org/publicdomain/zero/1.0/) applies to the data made available in this article, unless otherwise stated in a credit line to the data.

Conclusions Laparoscopic pyeloplasty combined with f-URS and FV-UAS is safe and effective for treating UPJO in patients complicated by renal caliceal stones.

Trial registration Retrospectively registered.

Keywords Ureteropelvic junction obstruction, Laparoscopic pyeloplasty, Flexible ureteroscopy, Flexible vacuumassisted ureteral access sheath

Background

Ureteropelvic junction obstruction (UPJO) is a common obstructive disease of the urinary tract. It is very common for UPJO patients to have coexistent renal calculi [1]. The main aim of therapy is to relieve the obstruction and remove the stones at the same time. Open pyeloplasty and pyelolithotomy have been the standard treatments for this disease in recent decades [2]. Currently, with the development of minimally invasive urology, laparoscopic pyeloplasty (LP) and robot-assisted laparoscopic pyeloplasty (RAP) are the most commonly performed surgical intervention for reliving stenosis [3, 4]. However, compared to traditional pyelolithotomy, an efficient and safe method for removing renal calculi, especially multiple renal stones, is still needed. Previous studies have shown that percutaneous nephrolithotomy and flexible cystoscopy may efficiently solve this problem [4, 5]. In this study, we demonstrated the clinical efficacy of using LP and a novel flexible vacuum-assisted ureteral access sheath (FV-UAS) during single-use flexible ureteroscopy(f-URS) in treating UPJO patients with coexisting multiple renal stones.

Methods

This retrospective study included 110 patients diagnosed with UPJO and multiple coexisting renal calculi at Shanxi Bethune Hospital and the First Hospital of Shanxi Medical University between March 2016 and January 2022. The patients were diagnosed by intravenous pyelography (IVP) and computed tomography (CT). The diagnostic criteria for ureteral obstruction were a half-time of more than 20 min after diuretic therapy on a renal scan and delayed nephrogram or excretion with hydronephrosis on radiological examination [6]. All the patients' renal stones were measured accurately via the automated 3D volume calculations based on computerized tomography performed by Thomas Tailly [7] and were broken up using a holmium laser.

All patients underwent surgery under general anaesthesia. In Group A, patients underwent traditional open pyeloplasty and pyelolithotomy. A 7.0 F double-J tube remained in place for 8 weeks, and a drain was placed in the retroperitoneal space. To ensure low pressure in the renal pelvis, the catheter remained in place for 7 days. The catheter and drain were removed in sequential order when the drain output was less than 20 ml for 24 h.

The UPJO in Groups B, C, and D were treated with LP. Patients were placed in the lateral decubitus position with the affected side facing upwards, and pneumoperitoneum was established via a Veress needle positioned in the umbilicus. The pneumoperitoneum pressure was maintained at 14 mm Hg by carbon dioxide, and when the pressure was stable, a classic three-port transperitoneal laparoscopy was performed. A 12-mm trocar for the camera was placed 30 mm superior to the umbilicus and lateral to the rectus muscle, and the two main operation trocars (5 and 12 mm) were placed 20 mm inferior to the costal margin of the left collarbone midline and 30 mm interior and superior to the anterior superior iliac spine. After the renal calculi were removed, the redundant pelvis tissue was cut using the method described by Kunlin Yang et al. [8], and standard Anderson-Hynes pyeloplasty was performed using a 4–0 Vicryl suture. The indwelling double-J tube, catheter and drain placement times were the same as Group A.

In Group B, patients underwent percutaneous nephrolithotomy (PCNL) to remove renal stones before LP. PCNL was performed with patients in a standard prone position, and puncture was performed as described by Thomas Knoll in a previous study [9]. Most patients underwent single-tract PCNL, and multiple accesses were also accepted for maximum clearance of the calculi.

In Group *C*, patients underwent surgery via a miniincision in the renal pelvis under the laparoscope, and the flexible cystoscope was inserted into the pelvis to extract the pelvic and calyceal stones through a 12-mm trocar. The mini-incision was not suitable for the final pyeloplasty, but it helped decrease the extravasation of the flushing agent when the cystoscope was used (shown in Fig. 1). When the clearance of stones was confirmed by cystoscopy, the patients underwent pyeloplasty.

Patients in Group D underwent surgery via a miniincision in the renal pelvis under the laparoscope, and the vacuum suction urethral access sheath (11 [inner diameter]/13 [external diameter] Fr; shown in Fig. 2) was inserted into the renal pelvis through a 12-mm trocar. Under direct vision of the single-use f-URS (shown in Fig. 1), the pelvic and calyceal stones were broken up using a holmium laser. The pieces of the stones were removed by the FV-UAS. Any stone pieces larger than 4 mm were extracted using a nitinol basket. Upon



Single used flexible ureteroscopy

Fig. 1 A. Total length of flexible cystoscope and single use flexible ureteroscopy; B. Maximal deflection of flexible cystoscope; C. Maximal deflection of single use flexible ureteroscopy

confirmation of complete stone clearance, the patients underwent pyeloplasty.

All patients were required to be followed up every 3–6 months after the operation in the first year and once a year thereafter. In the first year after the operation, patients underwent renal ultrasonography every 3 months and IVP every 6 months after the operation. Beginning in the second year after the operation, patients underwent IVP once a year. The postoperative outcome was evaluated by IVP mainly because the cost of IVP was significantly lower than that of CT. The follow-up period was at least 2 years. IVP and renal ultrasonography were necessary if patients had uncomfortable symptoms or pain in the flank. Surgery was considered successful if there was no residual renal stone larger than 4 mm in diameter, if pelvic/calyceal dilatation decreased on

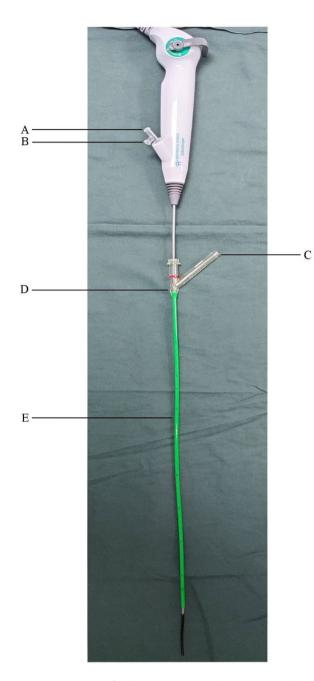

Fig. 2 The single used flexible ureteroscopy and suction ureteral access sheath. A. Work channel of single used flexible ureteroscopy; B. The irrigation fluid irrigation channel; C. Channel for vacuum suction; D. Tail of the suction ureteral access sheath; E. The scale on the surface of the suction ureteral access sheath, it could indicate the placement depth in uretero

IVP (as determined by measuring the size of the pelvis/ calyceal), or if renal drainage/function improved renographically (a radioisotope outflow level of the maximum activity within the first 30 min after radionuclide application was measured) [10, 11].

Patient characteristics, complication rate, bleeding amount, stone clearance rate, hospitalization cost, postsurgical pain (evaluated 1 week later after the operation, measured using a visual analogue scale, VAS) and pyeloplasty success rate were compared among all groups. Differences in the measured data were compared using a single-way analysis of variance after normality testing, the qualitative data were analyzed using the chi-square test, and the ranked data were analyzed by the rank-sum test. Differences were considered statistically significant if the *P* value was <0.05.

Results

Patients characteristics

There was no significant difference among the groups in terms of mean age (A, 23.21 ± 4.11 years; B, 28.53 ± 9.14 years; C, 26.19 ± 8.86 years; D, 25.19 ± 11.81 years); sex ratio (female/male, A, 13/12; B, 11/10; C, 16/17; D, 17/14); body mass index (A, 25.53 ± 1.82 kg/m²; B, 23.18 ± 3.61 kg/m²; C, 26.55 ± 3.34 kg/m²; D, 25.08 ± 3.86 kg/m²); total stone volume (A, 3.42 ± 0.16 cm³; B, 3.96 ± 0.21 cm³; C, 4.11 ± 0.51 cm³; D, 3.89 ± 0.41 cm³); stone volume in the renal pelvis; or stone volume in the upper, middle, or lower renal calyx. There was one 13 year-old patient in Group D. The preoperative clinical and demographic profiles of the patients are shown in Table 1.

Treatment efficacy

Successful surgery was considered successful if pyeloplasty was successful and the patient was stone free. The surgery success rates in Groups A, B, C and D were 68.00, 85.71, 78.79 and 94.29%, respectively. The difference in stone clearance rates among the four groups was significant. The stone clearance rate and pyeloplasty success rate were also used to assess treatment efficacy. The stone clearance rates in Groups A, B, C and D were 68.00, 85.71, 78.79 and 94.29%, respectively. The difference in stone clearance rates among the four groups was significant. The pyeloplasty success rates in Groups A, B, C and D were 92.00, 95.24, 93.94, and 94.29%, respectively. The pyeloplasty success rates were not significantly different among the four groups. The clinical profiles of the patients are shown in Table 2.

Patients postoperative clinical details

The operation time was ranked fist for Group В (189.41 ± 25.62) min), second for Group С (153.75 ± 26.13) min). third for Group D (138.85 ± 26.13) min) and fourth for group Α (189.41±25.62 min). The differences among the four groups were significant.

The amount of bleeding was 52.31 ± 5.81 ml in Group A, 89.84 ± 15.6 ml in Group B, 23.45 ± 13.33 ml in Group C and 25.12 ± 12.87 ml in Group D. Compared to that in Group D, the amount of bleeding was not significantly different in Group C but was significantly greater in

Table 1 Patients' preoperative clinical and demographic details

·	Group A	Group B (<i>n</i> =21)	Group C (n=33)	Group D (n=31)
	(n=25)			
Mean age ± SD (year)	23.21 ± 4.11 ^{abc}	28.53 ± 9.14^{ab}	26.19±8.86 ^a	25.19±11.81
Female/male	13/12 ^{abc}	11/10 ^{ab}	16/17 ^a	17/14
Body mass index (BMI)±SD	25.53±1.82 ^{abc}	23.18±3.61 ^{ab}	26.55 ± 3.34^{a}	25.08 ± 3.86
Total stone volume (cm^3) ± SD	3.42 ± 0.16^{abc}	3.96 ± 0.21^{ab}	4.11 ± 0.51 ^a	3.89 ± 0.41
Stone volume in renal pelvis $(cm^3) \pm SD$	1.86 ± 0.13^{abc}	1.92 ± 0.09^{ab}	1.83 ± 0.16^{a}	1.92 ± 0.21
Stone volume in upper renal calyx (cm ³) \pm SD	0.51 ± 0.09^{abc}	0.63 ± 0.11^{ab}	0.74 ± 0.06 ^a	0.66 ± 0.08
Stone volume in middle renal calyx (cm ³) \pm SD	1.11±0.12 ^{abc}	1.36 ± 0.11^{ab}	1.41 ± 0.31 ^a	1.39 ± 0.26
Stone volume in lower renal calyx (cm ³) \pm SD	1.58±0.21 ^{abc}	1.96±0.43 ^{ab}	1.81 ± 0.36^{a}	1.69±0.33

Abbreviations: a, compared to group D, P>0.05; b, compared to group C, P>0.05; c, compared to group B, P>0.05

	Group A	Group B	Group C	Group D
	(<i>n</i> = 25)	(<i>n</i> =21)	(<i>n</i> =33)	(n=31)
Stone clearance rate	17/25(68.00%) ^{abc}	18/21(85.71%) ^{ab}	26/33(78.79%) ^a	33/35(94.29%)
Success rate of pyeloplasty	23/25(92.00%) ^{def}	20/21(95.24%) ^{de}	31/33(93.94%) ^d	33/35(94.29%)
Success rate of operation	17/25(68.00%) ^{abc}	18/21(85.71%) ^{ab}	26/33(78.79%) ^a	33/35(94.29%)

Abbreviation: a, compared to group D, P<0.05; b, compared to group C, P<0.05; c, compared to group B, P<0.05; d, compared to group D, P>0.05; e, compared to group C, P>0.05; f, compared to group B, P>0.05

Groups A and B. Compared with that in Group A, the amount of bleeding in Group B was significantly greater.

The operation-related complications mainly included perirenal infection, urinary extravasation, and acute renal injury. In Group A, three patients suffered operationrelated complications (3/25, 12.00%), two patients suffered both perirenal infection and urinary extravasation and one patient suffered a perirenal infection, urinary extravasation and acute renal injury at the same time. In Group B, four patients suffered operation-related complications (4/21, 19.05%), one patient suffered both a perirenal infection and urinary extravasation and three patients suffered a perirenal infection, urinary extravasation and acute renal injury at the same time. In Group C, three patients suffered operation-related complications (3/33, 9.09%), two patients suffered both perirenal infection and urinary extravasation and one patient suffered an acute renal injury. In Group D, two patients suffered operationrelated complications (2/31, 6.45%), one suffered both a perirenal infection and urinary extravasation, and one suffered acute renal injury. The order from the highest to lowest operation-related complication occurrence rate was Group B, Group A, Group C and Group D. The differences among the groups were significant.

Postoperative pain was evaluated 1 week after surgery using the VAS. The VAS score was 6.61 ± 2.19 in Group A, 4.93 ± 1.85 in Group B, 2.92 ± 1.93 in Group C and 3.01 ± 1.63 in Group D. Compared with that in group D, the VAS score was not significantly different in Group C but was significantly higher in Groups A and B. Compared with that in group B, the score in Group A was significantly higher. The LOS was 14.09 ± 3.67 days in Group A, 16.13 ± 4.23 days in Group B, 11.89 ± 3.91 days in Group C, and 10.99 ± 4.67 days in Group D. Compared with that in Group D, the LOS was not significantly different in Group C but was significantly longer in Groups A and B. Compared with that in group B, the LOS in Group A significantly longer.

The hospitalization costs were 2669.84 ± 342.89 in Group A, 3811.20 ± 433.82 in Group B, 3289.56 ± 564.23 in Group C and 4156.14 ± 459.58 in Group D. The difference in operation time among the four groups was significant.

The follow-up durations were not significantly different among the four groups. The clinical profiles of the patients are shown in Table 3.

Discussion

UPJO is one of the most common urogenital congenital obstructive diseases. It has been reported that approximately 16–30% of UPJO patients have coexisting renal calculi^[1]. The effective relief of UPJO and removal of renal stones are the keys to successful treatment. Open pyeloplasty and pyelolithotomy are considered standard treatments in most medical centres. As minimally invasive urologic technologies advance, LP, RAP and antegrade balloon dilation have been demonstrated to be effective in relieving stenosis [12]. LP has been widely used in recent years because of its curative effect on exact and minimum injuries; some researchers even consider LP to be the "gold standard" for managing UPJO [13]. However, there is no consensus regarding the most efficient method for resolving renal calculi in UPJO patients.

Table 3 Patients' postoperative clinical and demographic details

	Group A (n=25)	Group B	Group C (<i>n</i> = 33)	Group D (<i>n</i> =31)
		(n=21)		
Operation time (minute)	126.44±32.51 ^{abc}	189.41±25.62 ^{ab}	153.75 ± 26.13^{a}	138.85±26.13
Bleeding amount (ml)	52.31 ± 5.81^{abc}	89.84±15.61 ^{ab}	23.45±13.33	25.12 ± 12.87
Complication rate	3/25(12.00%) ^{abc}	4/21(19.05%) ^{ab}	3/33(9.09%) ^a	2/31(6.45%)
(1) Perirenal infection and extravasation	3	4	2	1
(2) Acute renal injury	1	3	1	1
Post-surgical pain (Visual Analogue Scale, VAS)	6.61 ± 2.19 ^{abc}	4.93 ± 1.85^{ab}	2.92 ± 1.93	3.01 ± 1.63^{ef}
Length of stay (LOS, day)	14.09 ± 3.67^{abc}	16.13 ± 4.23^{ab}	11.89±3.91	10.99 ± 4.67
Hospitalization cost (dollar)	2669.84±342.89 ^{abc}	3811.20±433.82 ^{ab}	3289.56 ± 564.23^{a}	4156.14±459.58
Follow-up duration (month)	29.19 ± 8.21^{def}	32.03±10.19 ^{de}	28.68 ± 11.13^{d}	31.31±6.67

Abbreviation: a, compared to group D, P<0.05; b, compared to group C, P<0.05; c, compared to group B, P<0.05; d, compared to group D, P>0.05; e, compared to group C, P>0.05; f, compared to group B, P>0.05

In this research, the pyeloplasty success rates were not significantly different among the groups. The results revealed that LP and open pyeloplasty had the same effect on reliving the obstruction. We found that UPJO patients always had multiple coexisting renal calculi, and the size of was stones less than 2 cm. These stone features led us to believe that the stones they were easily distributed in the calyces.

The stone clearance rate was the lowest in the open surgery group because the stones in the calyces were easily missed as it was difficult to explore the calyces through the pelvic incision. On the other hand, the operation time and hospitalization cost were the lowest. Because the operative field in open surgery may be wider than that in other surgical methods and because assistants could help the surgeons finish some work to reduce the operation time, the efficacy of surgery improved. Moreover, open surgery requires the use of endoscopic equipment, so the hospitalization cost significantly decreases. However, the postsurgical pain score was highest in the open surgery group, as the incision was the largest. We may consider that traditional surgery is more suitable for treating UPJO patients with coexisting renal stones, especially those suffering financial hardship.

Percutaneous nephrolithotomy improved the stone clearance rate compared to that in Groups A and C, but was just lower than that in Group D. Using this method, multiple puncture panels may be necessary because it is difficult to access multiple renal calyces stones. However, multiple puncture panels significantly increase the risks of bleeding and acute renal injury. The operation time in Group B was the longest because patients first underwent PCNL in the prone position and were placed in the lateral decubitus position to undergo LP. As the puncture was guided by ultrasound, not direct vision, it may lead to injuries to the renal sinus arteries and veins. The high rates of perirenal infection and extravasation may be related to intraoperative renal irrigation, as the irrigation solution extravasated through the puncture panel. The LOS was the longest in Group B because patients who underwent PCNL were on bedrest for 5–7 days in case of surgery-related delayed renal haemorrhage. Therefore, as the operation time, bleeding amount, complication rate, and LOS were the highest among the four groups, PCNL may be more suitable for patients with good general physical health, especially those with single renal calyx stones or multiple pelvic stones.

Many researchers have reported the efficiency of renal stone clearance using a flexible cystoscope in UPJO patients, and we experienced the same outcome in this research. Compared with that in Group A, the traditional open surgery group, the stone clearance rate in Group C was significantly higher but lower than that in groups B and D. In addition, we also found that the bleeding volume, complication rate, VAS score, and LOS were significantly lower in Group C than in Groups A and B, demonstrating that the flexible cystoscope was a less invasive operation method. However, there is still a deficiency of this technique, as the use of flexible guiding tubes increase the operation time, the complexity of the procedure and the difficulty of controlling the flexible cystoscope [14]. In addition, plenty of washing fluid is needed and timely clearance of washing fluid is necessary to decrease the incidence of extravasation related perirenal infection.

As the results showed, compared to those of flexible cystoscopy, the operation times and complication rates of FV-RAS and f-RUS were significantly shorter and lower, and both the stone clearance rate and the hospitalization cost higher. The f-RUS was better for dealing with multiple calyceal calculi, especially in patients whose calculi were located at the acute infundibulo-ureteropelvic angle (IUPA) or the narrow infundibular neck of the calyx. The f-RUS had a larger active tip deflection that could reach 270° up or down and a slender size (tip/shaft, 7.2/8.5 F). The FV-RAS was placed into the pelvis through the small incision made near the location targeted stones removals. The urethral access sheath helps control the f-RUS, and vacuum suction significantly decrease the risk of extravasation of washing fluid during the operation.

Moreover, tiny fragments of stones can be sucked out directly through the sheath, which significantly decreases the time needed for extracting stones using a nitinol basket. Therefore there was a direct correlation between the highest surgery success rate and the highest stone clearance rate in Group D. However, the increase in hospitalization costs associated with single-use of the f-RUS (1050 dollars) and FV-RAS (150 dollars) may restrict further application of these systems.

The traditional open surgery procedure has significantly lower costs, but the renal stone clearance rates were low, and the surgical scars were significant. The renal stone clearance rate and the cost of PCNL seems acceptable, but the high complication rate is still a concern that cannot be ignored for most patients. The curative effect of LP and FV-RAS assisted f-RUS seemed to be the most favourable. However, most Chinese patients cannot afford treatment. All patients were fully informed of the advantages and disadvantages of each therapy before the operation. The final therapy was decided according to the medical diagnosis and with full respect for the wishes of the patients.

Conclusions

This study compared different methods of treating UPJO patients with coexisting renal calculi and demonstrated the safety and efficacy of using LP and a novel FV-RAS-during single-use f-RUS. This method decreases the infection risk and may help achieve better renal stone clearance rates. This study is limited by its retrospective design and the small number of patients. However, further clinical observation of a larger population of patients is needed to determine the safety and efficacy of the treatment.

Abbreviations

UPJO	Ureteropelvic junction obstruction
LP	Laparoscopic pyeloplasty
RAP	Robot-assisted laparoscopic pyeloplasty
FV-UAS	Flexible vacuum-assisted ureteral access sheath
f-URS	Flexible ureteroscopy
IVP	Intravenous pyelography
CT	Computerized tomography
PCNL	Percutaneous nephrolithotomy
VAS	Visual analog scale
IUPA	Infundibulo-ureteropelvic angled

Acknowledgements

Not applicable.

Author contributions

Yang Mi, project development, manuscript writing. Zhiqin Kang, Jingyu Wang, data collection, data management, manuscript writing. Liang Yan, data management. Jun Zhang, project development, manuscript writing. All authors contributed to data analysis, drafting or revising the article, have agreed on the journal to which the article will be submitted, gave final approval of the version to be published, and agree to be accountable for all aspects of the work.

Funding

This study was funded by Basic Research Program (Free exploration class) of Shanxi Province (No.202203021212092).

Data availability

The data that support the findings of this study are available from the corresponding author upon reasonable request.

Declarations

Ethics approval and consent to participate

All patients included in this study gave written informed consent and the informed consent of minor patient (age less than 16) was obtained from the legal guardians. This study complies with the guidelines for human studies welfare regulations. This study protocol was approved by Shanxi Medical University Ethical Review Board (approval number: SMUDL-2016-031) and the study was conducted ethically in accordance with the World Medical Association Declaration of Helsinki.

Consent for publication

Not applicable.

Competing interests

The authors declare no competing interests.

Author details

¹Department of Urology, Shanxi Academy of Medical Sciences, Shanxi Bethune Hospital, Taiyuan, Shanxi, People's Republic of China ²Department of Emergency, Shanxi Academy of Medical Sciences, Shanxi Bethune Hospital, Taiyuan, Shanxi, People's Republic of China ³First hospital of shanxi medical university, No. 85 Jiefangnan Road, Taiyuan 0300001, Shanxi, People's Republic of China

Received: 20 August 2023 / Accepted: 11 March 2024 Published online: 26 March 2024

References

- Skolarikos Andreas, Dellis Andreas, Knoll Thomas. Ureteropelvic obstruction and renal stones: etiology and treatment. J Urolithiasis. 2015;43(1):5–12.
- Paik ML, Wainstein MA, Spirnak JP, Hampel N, Resnick MI. Current indications for open stone surgery in the treatment of renal and ureteral calculi. J Urol. 1998;159(2):374–8. discussion 378-9.
- Jensen Pernille-Hammershøj. Berg Kasper-Drimer, Azawi Nessn-H. Robotassisted pyeloplasty and pyelolithotomy in patients with ureteropelvic junction stenosis. Scand J Urol. 2017;51(4):323–8.
- Cheng Yang J, Zhou ZX, Lu Z, Hao J, Wang L, Zhang C, Liang. Simultaneous treatment of ureteropelvic junction obstruction complicated by renal calculi with robotic laparoscopic surgery and flexible cystoscope. World J Urol. 2019;37(10):2217–23.
- Anil, Bansal AAV. Concomitant percutaneous nephrolithotomy and transperitoneal laparoscopic pyeloplasty for ureteropelvic junction obstruction complicated by stones. J Endourol. 2008;22(10):2251–5.
- Mustafa Kadihasanoglu U, Yucetas E, Karabay E, Sonmezay. Comparison of the outcomes of laparoscopic pyeloplasty with and without concomitant pyelolithotomy. Int Braz J Urol 2019 Sep-Oct;45(5):965–73.
- Thomas Tailly, Brandon R, Nadeau, Philippe D, Violette Y, Bao J, Amann, et al. Stone Burden Measurement by 3D Reconstruction on Noncontrast Computed Tomography is not a more accurate predictor of Stone-Free Rate after Percutaneous Nephrolithotomy Than 2D Stone Burden measurements. J Endourol. 2020;34(5):550–7.
- Kunlin Yang L, Yao X, Li C, Zhang T, Wang L, Zhang, et al. A modified suture technique for transperitoneal laparoscopic dismembered pyeloplasty of pelviureteric junction obstruction. Urology. 2015;85(1):263–7.
- Thomas Knoll F, Daels J, Desai A, Hoznek B, Knudsen E, Montanari, et al. Percutaneous nephrolithotomy: technique. World J Urol. 2017;35(9):1361–8.
- Wang X, Zhang Z, Peng N, Liu C. Retroperitoneal laparoscopic versus open dismembered pyeloplasty for ureteropelvic junction obstruction. J Xray Sci Technol. 2013;21(3):429–39.

- Rubenwolf P, Herrmann-nuber J, Schreckenberger R, Stein R, Beetz. Primary non-refluxive megaureter in children: single-center experience and follow-up of 212 patients. Int Urol Nephrol, 2016, (11): 1743–9.
- 12. Chunxiao Wei T, Wang S, Chen X, Ren X, Chen. Concomitant management of renal calculi and recurrent ureteropelvic junction obstruction with percutaneous nephrolithotomy and antegrade balloon dilation. J Int Med Res. 2020;48(5):300060520911252.
- 13. Murphy Declan, Challacombe Ben, Rane Abhay. Laparoscopic reconstructive urology. J Minim Access Surg. 2005;1(4):181–7.
- Hong P, Li Z, Zhu D, Zhuang L, Yang K, Hao H, Li X, et al. A simple modification for the usage of flexible cystoscope in modified laparoscopic pyeloplasty for Ureteropelvic Junction obstruction with renal calculi: a flexible Guiding Tube. Urol Int. 2019;102(3):262–8.

Publisher's Note

Springer Nature remains neutral with regard to jurisdictional claims in published maps and institutional affiliations.